

Cranial Bones

Facial Bones

Hyoid Bone

Sternum

Ribs

Costal Cartilage

Vertebrae

Sacrum

Coccyx

Clavicle

Scapula

Humerus



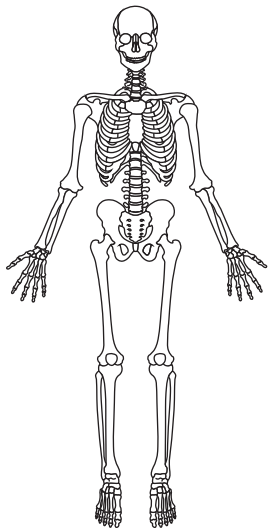

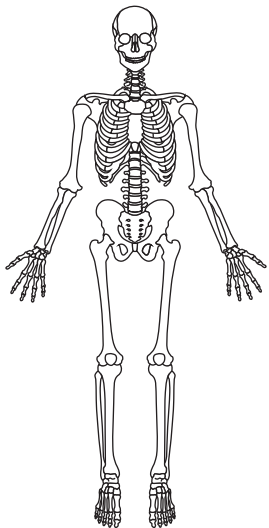

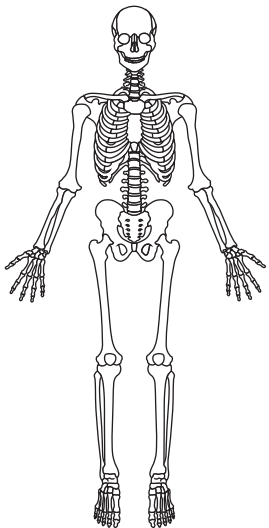

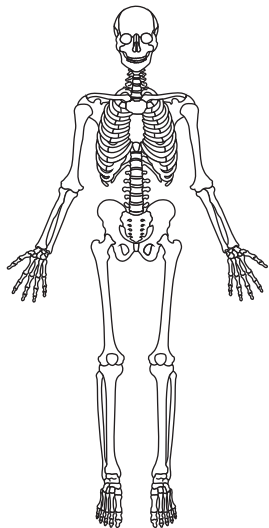

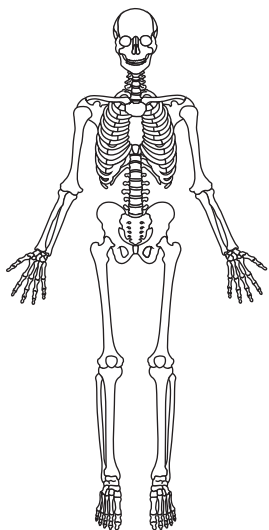

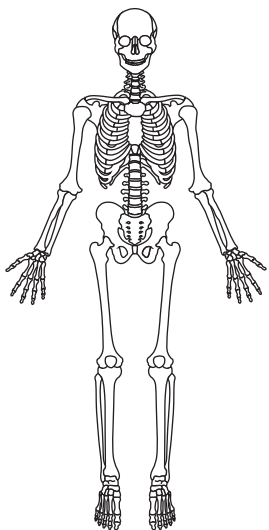

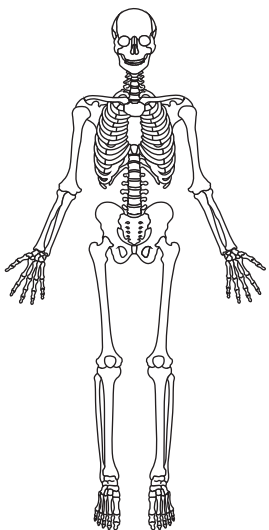

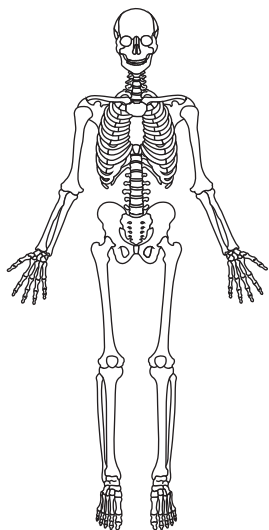

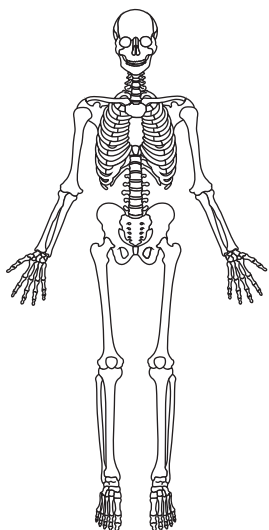

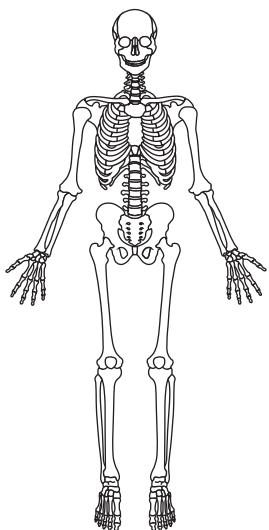

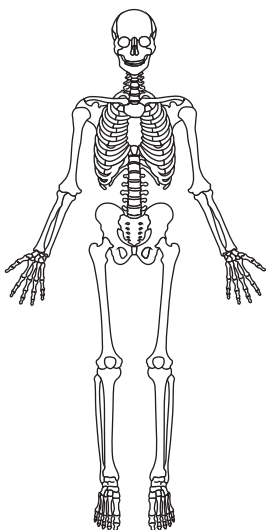

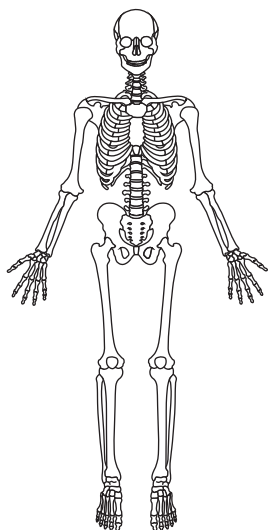

Ulna

Radius

Carpals

Metacarpals

Tarsals

Metatarsals

Phalanges

Pelvic Girdle

Femur

Patella

Fibula

Tibia